

Diclofenac sodium and Allopurinol induced Stevens Johnson Syndrome in pulmonary tuberculosis patients receiving intensive phase first-line antituberculosis drugs

by Desdiani Desdiani

Submission date: 09-Jun-2023 10:31AM (UTC+0800)

Submission ID: 2112164810

File name: Allopurinol_induced_Stevens_Johnson_Syndrome_in_pulmonary_1.pdf (622.52K)

Word count: 2103

Character count: 12033

(CASE REPORT)



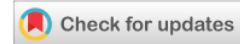

Diclofenac sodium and Allopurinol induced Stevens Johnson Syndrome in pulmonary tuberculosis patients receiving intensive phase first-line antituberculosis drugs

Desdiani Desdiani *

Department of Pulmonology and Respiratory Medicine, Faculty of Medicine, Sultan Ageng Tirtayasa University, Serang, Banten, Indonesia.

World Journal of Biological and Pharmaceutical Research, 2023, 04(02), 010-013

Publication history: Received on 23 April 2023; revised on 02 June 2023; accepted on 05 June 2023

Article DOI: <https://doi.org/10.53346/wjbpr.2023.4.2.0051>

Abstract

One of the life-threatening multi-organ emergency conditions is Stevens-Johnson Syndrome (SJS). Although this is a rare disease and manifests as drug reactions, this condition can cause death. We present a case of a 63-year-old male with Diclofenac sodium and Allopurinol induced Stevens-Johnson Syndrome in pulmonary tuberculosis patients receiving intensive phase first-line antituberculosis drugs. The patient was undergoing outpatient TB treatment at the end of the first month. The patient comes to the emergency department of the hospital because of shortness of breath, fever, blistered skin, nasal and oral mucosa, cracks and wounds, visible pus, red eyes accompanied by erythematous rash all over the body after previously taking diclofenac sodium and allopurinol given by the doctor because felt joint pain all over body and uric acid increased. On physical examination of the lungs, crackles and wheezing were heard in both lung fields. The chest radiograph shows infiltrates in both lung fields. Laboratory results showed leukocytosis and the results of other blood laboratory tests were still within normal limits. Patient diagnosed Stevens-Johnson Syndrome based on clinical, laboratory, and radiology examination results. The patient was given treatments using nasal canule oxygen of 5 litres/minute, intravenous fluid dehydration D5% : NaCl 0.9%, ceftriaxone injection, gentamicin injection, dexamethasone injection, cetirizine ranitidine injection, compresses w 0.9% NaCl liquid, 2.5% hydrocortisone ointment. The patient was treated in the Intensive Care Unit for 8 days. The patient had no history of previous drug allergies. In this case, the likelihood of Diclofenac sodium and Allopurinol induced Stevens-Johnson Syndrome in pulmonary tuberculosis patients receiving intensive phase first-line antituberculosis drugs, needs to be a concern, as well as the importance of evaluation and strict follow-up to prevent Stevens Johnson Syndrome disease.

Keywords: Stevens Johnson Syndrome; Diclofenac sodium; Allopurinol; Antituberculosis drug

1. Introduction

Steven Johnson Syndrome is a rare vesiculo bullous disease characterized by acute skin eruption involving the skin and mucous membranes. This hypersensitivity reaction characterized by hyperpigmentation, skin rashes, target skin lesions involving blistering, erosion over face, trunk and limbs. Some studies reveal the incidence of SJS to be around 1.2-6 patients per 1 million per year. Some studies show that there are more men experiencing SJS [1]. More than 100 types of drugs have been reported to have potential cause SJS [2-4]. SJS patients have a high mortality rate. Main therapy SJS patients are supportive treatment and other treatment options.

Diclofenac sodium is a type of nonsteroidal anti-inflammatory drug (NSAID) which is most widely used as an analgesic drug. Several studies have revealed cases of mucocutaneous drug reactions secondary to NSAID treatment [5]. Allopurinol is the first-line therapy for gout but carries the risk of serious side effects. Stevens-Johnson syndrome (SJS) is one of the causes of severe cutaneous adverse reactions that can be life-threatening. The degree of severity of the disease is based on the extent of the skin affected. Several mechanisms related to SJS have been formulated. One of the

* Corresponding author: Desdiani Desdiani

mechanisms is the formation of haptened products produced by the combination of allopurinol with self peptide which is mediated by the activation of specific T cell antigens [6].

14
16
Many studies revealed the effect of anti-tuberculosis drugs on the incidence of drug-induced hepatitis, influenza-like diseases, arthralgia, and other skin reactions, which in severe forms are mediated by immunological processes, namely Stevens-Johnson syndrome (SJS), toxic epidermal necrolysis (TEN), drug reactions, with eosinophilia and systemic symptoms. Although all anti-tuberculosis drugs carry the risk of inducing Stevens-Johnson syndrome, rifampicin is most commonly associated with its occurrence [7].

2. Case

13
A 63-years-old male was admitted to the emergency unit of the hospital with shortness of breath, the skin blisters, the nose and mouth mucosa looks broken and sore, red nodules with pus accompanied by red rashes all over the body (Figure A-D). The patient is undergoing intensive phase TB treatment at the end of the first month. The patient had complained of itching since the first week of taking TB medication and it got better after taking cetirizine. The patient then took diclofenac sodium and allopurinol given by the doctor because he felt joint pain all over his body and increased uric acid. The patient still appeared conscious but weak and had a fever of 39° C. On physical examination of the lungs, crackles and wheezing were heard in both lung fields. The chest radiograph showed infiltrates in both lung fields. Laboratory results showed leukocytes 16,800cells/ μ and eosinophils 7%. Patients diagnosed with Diclofenac sodium and Allopurinol induced Stevens Johnson Syndrome in pulmonary tuberculosis patients receiving intensive phase first-line antituberculosis drugs based on clinical, laboratory, and radiology examination results. The patient was given treatments using a nasal canule oxygen of 5 litre/minute, intravenous fluid dehydration D5% : NaCl 0.9% with a ratio of 3 : 1. The patient was also given treatments with ceftriaxone injection, gentamicin injection, dexamethasone injection, cetirizine ranitidine injection, compress 0.9% NaCl liquid 2 x 15 minutes on chafed lips, eyes and genitals, orabase 2 x daily, 2.5% hydrocortisone ointment 2 x daily for boils. The patient was treated in the Intensive Care Unit for 8 days. Day 9 the patient's condition improved and the wound began to dry. The patient was transferred to the inpatient room, and 3 days later was scheduled to be discharged. The patient has no previous history of drug allergies and has no comorbidities in his medical history (eg hypertension, diabetes mellitus, autoimmune disease, or malignancy). In this case, the likelihood of Diclofenac sodium and Allopurinol induced Stevens Johnson Syndrome in pulmonary tuberculosis patients receiving intensive phase first-line antituberculosis drugs, needs to be concerned, as well as the importance of evaluation and strict follow-up to prevent Stevens Johnson Syndrome disease.



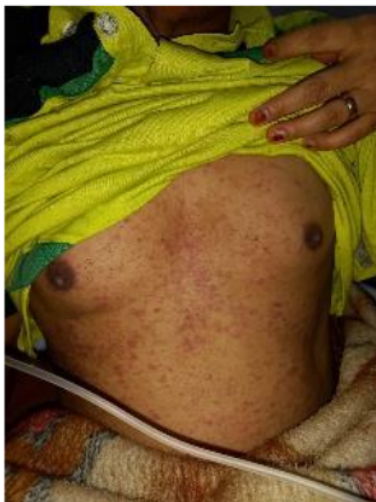

Figure 1 Patient's skin blisters



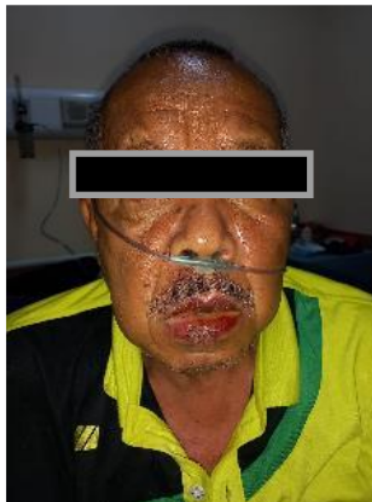

Figure 2 Patient's nose looks broken and sore



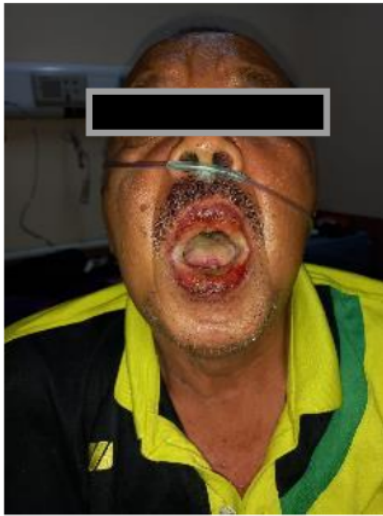

Figure 3 Crack and wound in Patient's nasal and oral mucosa



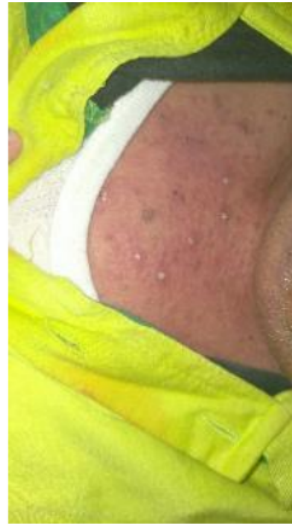

Figure 4 Red nodules with pus accompanied by red rashes all over the patient's body

3 Discussion

Stevens Johnson syndrome is a severe systemic disorder that has the potential to cause severe morbidity and death. SJS is a rare vesiculobullous disease characterized by acute skin eruptions involving the skin and mucous membranes. This is a type 4 hypersensitivity reaction with severe skin symptoms and is often accompanied by complications to several organs such as the liver, kidneys and lungs. The area of skin involved in Steven Johnson Syndrome and toxic epidermal necrosis is divided as the degree of epidermal detachment of less than 10% of the body surface is called SJS, 10-30% is considered a mixture of SJS and toxic epidermal necrosis, >30% is considered toxic epidermal necrosis. The most common causes of SJS are drugs, which account for 80% of all cases of SJS, namely NSAIDs, allopurinol, carbamazepine, phenobarbital, phenytoin, valproic acid. SJS associated with NSAIDs is relatively rare. A study of 135 cases of skin reactions secondary to NSAID use showed that the oxicam class and its derivatives caused SJS the most compared to other types of NSAIDS [8,9].

The exact pathogenesis of SJS remains to be further investigated, however, the mechanisms of apoptosis including the involvement of tumor necrosis factor, cytotoxic T cells- α , Fas (CD 95) and Fas ligand interactions are thought to be associated with this disease. The pathobiology of SJS involves specific immune reactions, specific alleles of human leukocyte antigen (HLA) to certain drug populations in the activation of cytotoxic T lymphocytes and natural killer cells. A variety of cytotoxic and immunological signals, launched to mediate disseminated keratinocyte death and epidermal shedding in SJS. If this condition is not treated it can cause excruciating pain, fluid loss, massive protein loss, bleeding, evaporative heat loss with hypothermia and infection [9,10]. In this case, the patient appeared shortness of breath, fever, skin full of red rashes, pus nodules, blisters, sores especially on the oral and nasal mucosa. This condition was experienced after the patient who was undergoing TB therapy for the first month, took diclofenac sodium and alupurinol drugs.

The characteristic pattern of SJS is extensive necrotic keratinocytes or necrosis that causes the thickened epidermis. Vacuolized hemorrhages to subepidermal blisters are found on the basement membrane. Superficial lymphohistocytic infiltrates, often perivascular, may be seen in the upper dermis. While varying numbers of eosinophils were observed in tissue infiltrates on biopsy with Erythema multiforme major, Stevens Johnson syndrome and toxic epidermal necrosis. Another study revealed less epidermal necrosis, more dermal inflammation and exocytosis in erythema multiform major compared to Stevens Johnson syndrome [11]. In this patient, skin blisters appeared, laboratory results of leukocytosis and eosinophilia.

The success of therapy is largely determined by early detection of disease, discontinuation of drugs suspected as the cause of SJS and intensive and supportive care in a hospital or Intensive Care Unit that is fully equipped. Several drug agents that are anti-inflammatory or immunosuppressive have been considered and tried as alternative therapeutic options, but there is no single drug that is effective and proven from clinical trials. The therapy given to this patient was D5% and NaCl 0.9% infusion, antibiotics, steroids, anti-inflammatory, anti-histamine, topical ointments and compresses [11].

4. Conclusion

We reported one case with Diclofenac sodium and Allopurinol induced Stevens-Johnson Syndrome in pulmonary tuberculosis patients receiving intensive phase first-line antituberculosis drugs. The likelihood of Diclofenac sodium and Allopurinol induced Stevens-Johnson Syndrome in Pulmonary Tuberculosis patients, it is necessary to pay attention, especially to drugs taken by patients other than anti-tuberculosis drugs, especially the NSAID class, which are taken together with the consumption of tuberculosis drugs. Although all antituberculosis drugs carry a risk of skin eruptions and SJS, rifampicin is most commonly associated with allergic reactions and SJS may occur.

Compliance with ethical standards

Acknowledgments

2
The authors express gratitude to the staff of Bhayangkara Brimob Hospital who have contributed in providing medical data and records as well as all our patient who were involved in this report.

Statement of ethical approval

3
The present research work does not contain any studies performed on animals/humans subjects by any of the authors.

Statement of informed consent

12
Written informed consent for the publication of this study was obtained from the patient's family. A copy of the consent form is available upon request.

References

- [1] Sateesh Kumar Reddy K, Shanmuga Kumar SD, Vijay Raghavendra NC, Sudheer Kumar K. A Case Report on Diclofenac Induced Stevens Johnson Syndrome. J Basic Clin Pharma 2018, 9(2): 109-110
- [2] Ward KE, Archambault R, Mersfelder TL. Severe adverse skin reactions to nonsteroidal antiinflammatory drugs: A review of the literature. Am J Health Syst Pharm 2010, 67(3):206-213. DOIs: <https://doi.org/10.2146/ajhp080603>.
- [3] Morelli MS, O'Brien FX. Stevens-Johnson syndrome and cholestatic hepatitis. Dig Dis Sci 2001, 46(11):2385-8. DOI: <https://doi.org/10.1023/A:1012351231143>.
- [4] Roujeau JC, Kelly JP, Naldi L, et al. Medication use and the risk of Stevens-Johnson syndrome or toxic epidermal necrolysis. N Engl J Med 1995, 333(24):1600-1607. DOI: <https://doi.org/10.1056/NEJM199512143332404>.
- [5] Gupta SS, Sabharwal N, Patti R, Kupfer Y. Allopurinol-induced stevens-sohnson syndrome. American Journal of Medical Science 2019, 357(4): 348-351
- [6] Jin HJ, Kang DY, Nam YH, Ye YM, Koh YI, Hur GY, et. al. Severe cutaneous adverse reactions to anti-tuberculosis drugs in korea patients. Allergy Asthma Immunol Res 2021, 13(2): 245-255
- [7] Stern RS, Biogby M. An expanded profile of cutaneous reactions to NSAIDS, Reporting to a specialty based system for spontaneous reporting of ADRs. JAMA 1984, 21:252-65.
- [8] Saha K. Toxic epidermal necrolysis, current concept in pathogenesis and treatment. India Dermatol Venereal Leprol 2000, 66:7-10.
- [9] Chism S, Chung CH. Update on pathobiology in SJS and TEN. Dermatologic sinica 2013, 3:175-180.
- [10] Mockenhaupt M. The current understanding of SJS and TEN. Expert review of Clinical Immunology 2014, 7:803-15.
- [11] HHFHo Diagnosis and treatment of SJS and TEN. The Hong Kong Medical Diary 2008, 13:17-20.

Diclofenac sodium and Allopurinol induced Stevens Johnson Syndrome in pulmonary tuberculosis patients receiving intensive phase first-line antituberculosis drugs

ORIGINALITY REPORT

14%

SIMILARITY INDEX

11%

INTERNET SOURCES

5%

PUBLICATIONS

5%

STUDENT PAPERS

PRIMARY SOURCES

1	www.researchgate.net Internet Source	2%
2	Submitted to Universitas Indonesia Student Paper	2%
3	gsconlinepress.com Internet Source	1%
4	Submitted to London Metropolitan University Student Paper	1%
5	ejournal.unsrat.ac.id Internet Source	1%
6	Submitted to Cardiff University Student Paper	1%
7	Sarah S. Samimi. "Stevens-Johnson Syndrome Developing in a Girl with Systemic Lupus Erythematosus on High-Dose Corticosteroid Therapy", <i>Pediatric Dermatology</i> , 1/2002 Publication	1%

8	Absolute Hospital Medicine Review, 2016. Publication	1 %
9	livrepository.liverpool.ac.uk Internet Source	1 %
10	galiciaclinica.info Internet Source	<1 %
11	japsonline.com Internet Source	<1 %
12	tessera.spandidos-publications.com Internet Source	<1 %
13	Johan Arvidson. "Toxic epidermal necrolysis and hemolytic uremic syndrome after allogeneic stem-cell transplantation", Pediatric Transplantation, 9/2007 Publication	<1 %
14	www.science.gov Internet Source	<1 %
15	www.wjgnet.com Internet Source	<1 %
16	Hyun Jung Jin, Dong Yoon Kang, Young Hee Nam, Young Min Ye et al. "Severe Cutaneous Adverse Reactions to Anti-tuberculosis Drugs in Korean Patients", Allergy, Asthma & Immunology Research, 2021 Publication	<1 %

Exclude quotes On

Exclude matches Off

Exclude bibliography On